



# LIFE CARE REGENERATION ASSOCIATION

Registered Under Societies Registration Act. XXI of 1860 Regn. No. S-57088  
An Institution & Rehabilitation Center for Child Development

## Sponsorship form for financial Assistance for Liver Transplant/Treatment

### Patient's Details

**Patient Name:- KHUSHVI VARYANI** **MAX Reg.:- SKMS691576**  
**Concern Doctor:- Dr. SUBHASH GUPTA Dr. VIKRAM KUMAR**  
**Disease:- Biliary Atresia**  
**Treat Advised:- Liver Transplant**  
**DOB:- 24-06-2024 / Age: 4 months / Height:- 52 cm / Weight: 6 Kgm / Sex:- Female**  
Khushvi is 4months old suffering from liver disease by birth. She is evaluated by Dr. SUBHASH GUPTA and found to have case of Biliary Atresia liver disease. He advised her for liver transplant. She needs this surgery/procedure as soon as possible for saving her life.  
Her surgery/transplant will take place at Max Hospital-Saket.  
But the surgery and treatment is very expensive. She belongs to a very poor family. Her father works as a Photographer in a Photo studio shop in Jaipur, Rajasthan. Due to very poor condition of family, They are unable to afford the whole expenses (Rs. 15, 50,000/-) of the transplant & treatment.  
So their request to "LCRA" to sponsor the surgery and treatment expenses of the child.



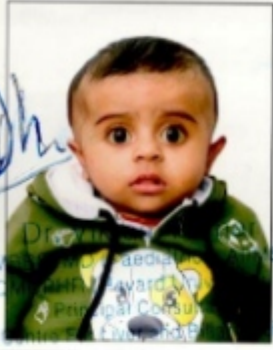

Baby  
KHUSHVI

### Family Details

**Father Name:** Sh. TUSHAR VARYANI **Age:** 30 Yrs **Education:** Under Graduate **Occupation:** Photographer  
**Mother Name:** Smt. HIMANSHI **Age:** 28 Yrs **Education:** 12<sup>th</sup> Passed **Occupation:** Housewife  
**Family members:** 3 (Three) **No. of Children:-** 1 Girl  
**Number of Earning Person:** 1 (One) **Annual Income Approx:** Rs. 200,000/- (Two Lacs only)  
**Permanente Address:** 1A, Pankaj Marg, Govind Nagar West, Amer Road, Jaipur, Rajasthan – 302002.

### Medical Treatment Details

**Max Registration:** SKMS691576 **Date of Admission/Surgery:-** \_\_\_\_\_  
**Diagnosis Disease:** Biliary Atresia  
**Treatment Prescribed:** Liver Transplant

**Concerned Doctor or Surgeon Name:** Dr. SUBHASH GUPTA Dr. VIKRAM KUMAR (Max Saket)

#### Expenditure for which financial assistance required:-

**Total Cost of Surgery and Treatment:** Rs. 20,00,000/-  
**Other discount from hospital:** Treatment Under Poor Patient Category  
**Total Cost of Surgery after Discount:-** Rs. 15.5 Lacs  
**Family Contribution:-** Rs. 10 Lacs  
**Total Amount of Fund Required for Treatment:** Rs. 5.5/- Lacs  
**(After family contribution)** (Five Lacs Fifty Thousand Only)

**Hospital Name & Address**  
Max Super Speciality Hospital (WB)  
1 PE Road, Saket, New Delhi -110017

#### Declaration:-

I declare that the information given above is true and I am not able and not in position to afford the treatment expenses of the child.

  
Signature of the Parents/Guardian


for LCRA  
Authorised Signatory

Date:- 21-11-2024  
Place:- New Delhi

All Contribution to 'LCRA' are exempted from Income Tax U/S 80G of IT Act 1961 DIT(E)2008-09/L-669/1186 & 2011-12/3002

**-: Your Support Can Be Save Someone Life :-**

Head Office:- A-223 LGF, Shivalik, Malviya Nagar, New Delhi-110017  
Branch Office:- B-304 LGF, Chattarpur Extn., Behind Nanda Hospital, New Delhi-110074  
Rehabilitation Center:- B-97/2, Chattarpur Extn. Nr. Nanda Hospital New Delhi-110074  
Website: www.lcraindia.org, E-mail: info@lcraindia.org  
Phone: 011-46051431, 46016644, 9910061644

  
Dr. Vikram Kumar  
MBBS, MD (Paediatrics, AIIMS)  
HN:QMCPH (Harvard University, USA)  
Principal Consultant  
Max Centre For Liver and Biliary Sciences  
Max Super Speciality Hospital-West Block  
1, Press Enclave Road, Saket, New Delhi-110017  
Dr. SUBHASH GUPTA (Sr. Consultant)  
(DMC Regn. No. - 45483)  
Doctor's Name with Depart./Seal  
1, Press Enclave Road, Saket, New Delhi-110017  
(DMC Regn. No. - 45483)



Life Care Regeneration Association  
Head Office:- A-223, LGF, Shivalik,  
Malviya Nagar, New Delhi-110017

19/11/2024

**To whom it may concern**

This is to certify that, Baby Khushvi Viryani D/O Mr. Tushar Viryani age 04 months, R/O, 1-A, Pankaj Marg, Govind Nagar west, Amer Road, Jaipur Rajasthan. (Max registration no. SKMS 691576): is suffering from Biliary Atresia and needs liver transplant as soon as possible.

The cost of Pediatric Living Donor Liver Transplant (with in same blood group) in Max Super Speciality Hospital, Saket New Delhi is **15.5 Lacs Rupees (twin sharing room) +GST on bed charges.**



Dr. Subhash Gupta  
Senior Consultant

Liver Transplant & Gastro Surgery

**Dr. Subhash Gupta**  
MS (AIIMS), FRCSED, FRCS (Glas)

Liver and Biliary Sciences

Max Super Speciality Hospital-West Block  
1, Press Enclave Road, Saket, New Delhi-110017  
PMC Regn. No. 27710

**Max Super Speciality Hospital, Saket  
(West Block)**

1, Press Enclave Road, Saket, New Delhi - 110 017  
For medical service queries or appointments,  
call: +91-11 6611 5050

[www.maxhealthcare.in](http://www.maxhealthcare.in)

**Max Healthcare Institute Limited**

Regd. Office: 401, 4th Floor, Man Excellenza, S. V. Road,  
Vile Parle (West), Mumbai, Maharashtra - 400 056  
T: +91-22 2610 0461/62

E: [secretarial@maxhealthcare.com](mailto:secretarial@maxhealthcare.com)

(CIN: L72200MH2001PLC322854)



Baby Khushi (Jaipur)  
Sm/E

12pm  
18/11/24

DOB: 24<sup>th</sup> June 24

BW = 3.50 kg.

T/NVO / cry after 3 minutes PPV  
 NICU for 24 hours observation.

↓  
5.8 kg

Jaundice - 5 days  $\bar{e}$  stool yellow

Progressively increasing.

Abdominal distension since birth  $\rightarrow$  increasing.

No h/o bleed/melena/altered sensorium / ascitic tap  
 No h/o bluish nodules / # / rash / dry skin / abnormal body movements  
 No loose stools

h/o poor weight gain (mixed feeding)



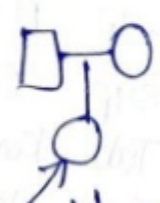

h/o ICP  $\oplus$   
 No h/o GB stones



Surgical scars  $\oplus$   
 L = 8cm firm/well defined  
 S = 5cm  
 No shifting dullness

O/E PR = 140/min CRT < 3 seconds  
 RR = 45/min  
euthermic

Active/alert/playful

Icterus  $\oplus$  s/o vit D  $\oplus$  dey.  
 Palmar erythema  $\oplus$

Past evaluation

Bopsy (DOL 26/32) → Portal infl. ⊕, bile ductular proliferation  
DPM ⊕, bile plugs ⊕, ECT ⊕, Emh ⊕

Pre Kasai Bil = 7.3/3.25, ALT = 281

↓  
Kasai Sx on DOL 32 (Pre op cholangiogram  
s/o BA (both RHO/LHO))

↓  
No decrease in bilirubin

Latest 19/09/24

1541  
LFT = 7/4.1/144/381/31207/5.96/3.91

Δ = Neonatal cholestasis with pigmented stool with  
growth failure with portal HTN (NB)

S/P Kasai (DOL 32)

Etiology: ? Biliary atresia

Baby BG ⊕ 0 ⊕  
Parents 0 ⊕

- R Drop kidsich 2ml PO OD --o--
- Cap Evion 200mg 1cap PO OD --o--
- Syr A to Z 5ml PO OD --o--
- Syr Calimax-P 5ml PO BD --o--
- Tab Kenadion 10mg 1tab PO twice weekly
- Syr Udcamant (5ml/120ml) 1.5ml PO BD o--o

CBC, LFT, KFT, PT/INR, Ammonia (meet ms. moi)

Counselled for liver transplantation.

7577051604

Visit Room 3

Donor workshop

R/V E reports

Larger signs explained.

Nasoblar drops 2° OD  
Syr Maxtra 1.5ml PO BD

M/Id



Baby Khushvi Varyani

4 months / Female (Jaipur)

18/11/24

DOB -> 24/06/24. non consanguineous marriage

FTND [Vacuum assisted]

Bt wt - 3.5 kg.

NICU admission for 1 day immediate post partum.

Jaundice immediate post op

Under on evaluation. Biliary atresia

underwent biopsy 22/7/24 -> Neonatal cholestasis  
No biliary obstr extrahepatic

Underwent Kasai 26/7/24.

Post Kasai. baby is having persistent clay coloured stool  
with raising bilirubin.

Immunised upto date

Activity of baby Normal

19/9/24

Bili - 6.99.

D.B - 4.1

AST/ALT - 154/144.

ALP - 381

GAT - 1207.

TfRb - 3.9

DEPARTMENT OF PEDIATRIC CARDIOLOGY AND CONGENITAL HEART DISEASES

TRANSTHORACIC ECHOCARDIOGRAPHY REPORT

Name : KHUSHVI VARYANI	Max ID : SKMS.691576
Age /DOB : 4 MONTHS 25 DAYS/F	DATE : 19.11.2024
REFERRED BY : DR VIPUL GAUTAM	
INDICATION : BILLARY ATRESIA, POST KASAI	
Weight: 6.1 KG	SPO2: 100 %
	HR: 152 BPM

**FINAL IMPRESSION:**

- STRUCTURALLY NORMAL HEART
- MILD TR, PG : 20 MMHG
- NO LVOTO, NO AR
- NO RVOTO, NO PR
- NORMAL BIVENTRICULAR FUNCTION
- NORMAL CHAMBER DIMENSIONS
- NORMAL PA PRESSURE

**Segmental analysis**

Situs	: Solitus,
Cardiac Position	: Levocardia
Atrioventricular connection	: Concordant
Ventriculoarterial connection	: Concordant
Ventricles Loop	: D loop
Great Vessels Relation	: Normally related
Pulmonary veins	: normal connection
Systemic Veins	: Normal connection
Atrial septum	: Intact
Ventricular septum	: intact
Tricuspid valve	: Mild TR, PG = 20 mmHg
Mitral valve	: Normal, No MR

**Max Super Speciality Hospital, Saket**

**(East Block) - A Unit of Devki Devi Foundation**

(Devki Devi Foundation registered under the Societies Registration Act XXI of 1860)

Regd. Office: 2, Press Enclave Road, Saket, New Delhi-110 017

For medical service queries or appointments, call: +91-11-2651 5050

Fax: +91-11-2651 0050

www.maxhealthcare.in

Tricuspid, Normal, No LVOTO, And No AR

Pulmonary valve : Normal, No RVOTO, No PR

Branch Pulmonary arteries : Confluent and Adequate Sized, RPA: 7.3 mm & LPA: 7.6 mm

LV/RV Systolic Function : Normal. EF: 60%, TAPSE: 14 mm

Chamber Dimension : Normal

Diastolic dysfunction : No IVC congestion

Aortic arch : Left Arch, Normal arch branches, No COA

CORONARY : Normal

Ductus arteriosus : No ductal shunt

Others : No pericardial effusion/No vegetation/No thrombus

**M MODE ANALYSIS**

IVSd : 5.3 mm	IVSs : 7 mm
LVIDd : 24 mm	LVIDs : 14 mm
LVPWd : 6 mm	LVPWs : 7.7 mm
RVIDd : 8.4 mm EF : 60%	LA/AO : 17/14 mm

**Doppler:**

Mitral: E/A= 102/89 cm/sec

Tricuspid: E/A = 69/62 cm/sec

Aortic velocity: 88 cm/sec

Pulmonary velocity: 101 cm/sec



Dr Gaurav Kumar (DMC:5978)  
Senior Consultant  
Paediatric Cardiology

---

Dr Mohit Jindal (DMC : R-8563)  
Fellow  
Paediatric Cardiology



A correct diagnosis is three  
fourth the remedy!!



Lab ID	: 2407102577 -H24/21657	Registration Date & Time	: 20-Jul-2024 17:37
Name	: <b>BABY. HIMANSHI</b>	Sample Date & Time	: 20-Jul-2024 17:37
Sex/Age	: FEMALE / 26 Days	Report Date & Time	: 22-Jul-2024
Bill. Loc.	: GAYATRI DIAGNOSTIC (NEO CLINIC)		
Ref. By.	:		

## HISTOPATHOLOGY

### Specimen

Liver biopsy

### Gross Description

Two cores of tissue, msg 0.4-1 cm.

### Microscopic Description

Sections examined show distorted liver parenchyma architecture with lobular cholestasis, portal mixed inflammatory infiltrate, bile ductular proliferation, with elongated and angulated ductules and bile plugs. There is focal giant cell transformation (periportal) and focal extramedullary hematopoiesis.

### Diagnosis

Neonatal cholestasis.

Possibility of Extrahepatic biliary atresia is suggested.

Modified Ishak staging:: 2/6

Advised:: Clinical correlation with imaging & biochemical parameters.

----- End Of Report -----

All stained slides and paraffin blocks labeled H24/21657 will be preserved for 2 years.

Page 1 of 1

Approved On : 22-Jul-2024 17:31  
Printed on : 22-Jul-2024 17:31

Approved By :   
Dr. Maneesh Kumar Vijay  
MD (AIIMS, New Delhi)  
Histo & cytopathologist  
RMC NO : 25988

This is an electronically authenticated report.


**HEAD OFFICE** : D-329, Siddharth Nagar, Behind NWR, Near Jawahar Circle, Jaipur - 302 017 Mob.: 7023911115  
**BRANCH** : Akshat Retreat, 412, 4th Floor, Opp. SMS Hospital Gate No.1, Tonk Road, Jaipur - 302 001 Mob.: 7340311115



भारत सरकार  
Government of India

आधार

Aadhaar no. issued: 24/10/2011



तुषार वर्यानी  
Tushar Varyani  
जन्म तिथि/DOB: 14/08/1994  
पुरुष/ MALE

आधार पहचान का प्रमाण है, नागरिकता या जन्मतिथि का नहीं।  
इसका उपयोग सत्यापन (ऑनलाइन प्रमाणीकरण, या क्यूआर कोड/  
ऑफलाइन एक्सएमएल की स्कैनिंग) के साथ किया जाना चाहिए।  
**Aadhaar is proof of identity, not of citizenship  
or date of birth. It should be used with verification (online  
authentication, or scanning of QR code / offline XML).**

1177

मेरा आधार, मेरी पहचान

भारतीय विशिष्ट पहचान प्राधिकरण  
Unique Identification Authority of India

आधार

पता:  
पुरुषोत्तम वार्यानी, 1-ए, पंकज मार्ग, गोविन्द नगर वेस्ट,  
अमेर मार्ग, जयपुर, त्रिपोलिया बाजार, जयपुर,  
राजस्थान - 302002



Address:  
S/O, Purushottam Varyani, 1-a,, Pankaj Marg,  
Govind Nagar West, Amer Road, Jaipur, PO:  
Tripoliya Bazar, DIST: Jaipur,  
Rajasthan - 302002

Details as on: 02/08/2024

1177

VID : 9194 6440 1413 4856

1947 | help@uidai.gov.in | www.uidai.gov.in

भारत सरकार  
Government of India

आधार

Aadhaar no. issued: 15/07/2013



हिमांशी  
Himanshi  
जन्म तिथि/DOB: 30/11/1996  
महिला/ FEMALE

आधार पहचान का प्रमाण है, नागरिकता या जन्मतिथि का नहीं।  
इसका उपयोग सत्यापन (ऑनलाइन प्रमाणीकरण, या क्यूआर कोड/  
ऑफलाइन एक्सएमएल की स्कैनिंग) के साथ किया जाना चाहिए।  
**Aadhaar is proof of identity, not of citizenship  
or date of birth. It should be used with verification (online  
authentication, or scanning of QR code / offline XML).**

6304

मेरा आधार, मेरी पहचान

भारतीय विशिष्ट पहचान प्राधिकरण  
Unique Identification Authority of India

आधार

पता:  
द्वारा: तुषार वर्यानी, 1 ए, पंकज मार्ग, गोविन्द नगर वेस्ट  
आमेर रोड, जयपुर, त्रिपोलिया बाजार, जयपुर,  
राजस्थान - 302002



Address:  
C/O: Tushar Varyani, 1 A, Pankaj Marg,  
Govind Nagar West Amer Road, Jaipur, PO:  
Tripoliya Bazar, DIST: Jaipur,  
Rajasthan - 302002

Details as on: 10/08/2024

6304

VID : 9111 4720 7759 5007

1947 | help@uidai.gov.in | www.uidai.gov.in